Nonunion After Clavicle Osteosynthesis: High Incidence of *Propionibacterium acnes*

Elizabeth B. Gausden, MD,* Jordan Villa, MD,* Stephen J. Warner, MD, PhD,* Mariya Redko, BS,* Andrew Pearle, MD,* Andy Miller, MD,* Michael Henry, MD,* Dean G. Lorich, MD,† David L. Helfet, MD,* and David S. Wellman, MD*

Objective: The objective of this study was to review the etiology of clavicle nonunions after osteosynthesis and investigate the outcomes of a treatment with a single-stage revision.

Design: Retrospective case series.

Setting: Orthopaedic specialty hospital.

Patients: Twenty cases of nonunion after osteosynthesis of the clavicle were identified. The average age was 44 years (± 13 years). In 9 cases, there was catastrophic implant failure that prompted the revision surgery. In the 18 cases in which cultures were taken, 15 of the 18 (83%) were treated as infections with a course of antibiotics. In 14 cases, the cultures were positive for *Propionibacterium acnes*.

Results: Fifteen patients were treated with a prolonged course of antibiotics. Eighteen patients had follow-up, and the average time to radiographic union was 22 weeks. There were no cases of nonunion after revision surgery.

Conclusions: There is a high rate of positive cultures in cases of nonunion after osteosynthesis of the clavicle. This suggests the etiology of midshaft clavicle nonunions may result from a combination of suboptimal mechanical fixation and latent infection. Our treatment protocol of superior and anterior plating, interfragmentary fixation, bone grafting, and appropriate antimicrobial treatment of latent infections has resulted in 100% union rate.

Key Words: clavicle nonunion, clavicle infection, implant failure, *Propionibacterium acnes*, clavicle osteosynthesis, clavicle fracture

Level of Evidence: Prognostic Level IV. See Instructions for Authors for a complete description of levels of evidence.

(J Orthop Trauma 2017;31:229–235)

Accepted for publication December 2, 2016.

Supported by the May and Samuel Rudin Foundation.

The authors report no conflict of interest.

This study was approved by HSS IRB # 2015-001.

Reprints: Elizabeth B. Gausden, MD, Hospital for Special Surgery, New York, NY 10021 (e-mail: gausdene@hss.edu).

Copyright © 2016 Wolters Kluwer Health, Inc. All rights reserved. DOI: 10.1097/BOT.00000000000770

J Orthop Trauma • Volume 31, Number 4, April 2017

INTRODUCTION

The incidence rate of clavicle fractures is 5.8 cases per 10,000 person-years.¹ In 1960, Neer² reported a higher nonunion rate in clavicle fractures after operative treatment compared with clavicle fractures treated nonoperatively. For the next 3 decades, there was a tendency to treat midshaft clavicle fractures nonoperatively. After 2005, this approach shifted, as a series of reports from Robinson et al³ and Hillen et al⁴ reported unacceptably high rates of nonunion in midshaft clavicle fractures treated nonoperatively. Since 2005, there has been a change in practice toward treating these fractures with osteosynthesis.^{5,6}

The complications of clavicle osteosynthesis frequently discussed in the literature include cosmetic dissatisfaction, numbness, and symptomatic implants.^{7,8} The rate of nonunion after osteosynthesis of the clavicle has been reported between 1.4% and 4.6%.^{8–12} Although studies have examined risk factors for malunion or nonunion in patients undergoing nonoperative management of clavicle fractures,^{13,14} there is limited literature pertaining to risk factors for patients after operative management. Female sex, increased age, comorbidities, and treatment at a community-based practice increase the odds of nonunion after operative treatment^{10,15}; fracture comminution and alcohol intoxication at the time of injury are associated with increased rates of complications.^{16,17}

The literature pertaining to infection after osteosynthesis of clavicle fractures is also scant. The infection rate after open reduction and internal fixation of clavicle fractures is reported between 1.8% and 7.8%.^{16,18} In one series of cases of infection after plate fixation of clavicle fractures, the authors reported that 4 of 6 infected patients went on to chronic nonunion.¹⁹ To date, a single case report and 2 small case series have identified *Propionibacterium acnes* after clavicle osteosynthesis.^{19–21}

With the documented increase in operative fixation of clavicle fractures in recent years,^{5,6} it is important for orthopaedic surgeons to be familiar with complications related to osteosynthesis. The purpose of this study was to better understand potential causes of clavicle nonunion after osteosynthesis and to determine the outcome of a single-stage protocol. We hypothesized that the indolent infection rate among patients who develop nonunion after clavicle osteosynthesis is high and that a single-stage revision surgery followed by targeted antibiotic therapy would produce successful outcomes.

www.jorthotrauma.com | 229

From the *Hospital for Special Surgery, New York, NY; and †Department of Orthopaedic Surgery, Weill Cornell Medical College, New York, NY.

PATIENTS AND METHODS

After approval from the institutional review board, a search was conducted using the orthopaedic trauma service database using operative case logs at a single institution to identify all patients treated for a nonunion of the clavicle between 1995 and 2014. A secondary search for cases was performed using the International Classification of Diseases, Ninth Revision codes of 733.82 (nonunion) and 810.00 (clavicle fracture) in combination. Inclusion criteria were previous treatment of a midshaft clavicle fracture with osteosynthesis, presence of a nonunion at least 6 months after the index surgery based on clinical and radiographical examination, and age older than 18 years. In addition, refracture within 2 months after removal of the clavicle plate in the absence of significant trauma to the clavicle was also considered a nonunion and those patients were included in the study. Cases were also included as nonunions if there was implant failure and no evidence of healing by 4 months after the index surgery. One patient with no postoperative imaging was excluded.

The data were collected to define patient characteristics, comorbidities, and concomitant injuries. Radiographs were reviewed and, when available, the original fractures were classified according to the OTA/AO classification.²²

Surgical Technique

The patient is positioned supine on a radiolucent table. Antibiotics are held to obtain cultures. The operative extremity is prepped and draped free, and the clavicle is prepped widely. In cases where iliac crest bone graft (ICBG) was used, the iliac crest was prepped and draped simultaneously. In all cases, the skin incision from the index procedure was used and in certain cases extended. The skin is prepped according to individual surgeon preference, with either betadine or chlorhexidine. Antibiotics are held before skin incision. The supraclavicular nerves are identified and protected. The fracture site is identified and previous plate and screws, or intramedullary rods are removed. Then, the nonunion site is debrided thoroughly with rongeurs and curettes as described previously.²³ Soft tissues and fibrous nonunion tissue are debrided, and this tissue is immediately transferred into sterile containers, avoiding touching the tissues with surgical gloves.

According to our institutional protocol, 5 specimens are sent for anaerobic and aerobic cultures. Five different instruments are used to take the 5 cultures, and they are each harvested from a unique area of the wound after all previously placed hardware has been removed. Intravenous antibiotics are then dosed. The specimens are inoculated to standard aerobic and anaerobic media; thioglycolate broth cultures are incubated anaerobically for 14 days, as previously described.²⁴

Tricortical ICBG is used when a large defect or shortening is present as deemed necessary by the primary surgeon; otherwise demineralized bone graft is used. The nonunion site is then reduced, paying close attention to length and rotation. Choice of plate varies based on the fracture pattern, quality of bone, and the size of the patient and their covering soft tissues. In general, our preferred fixation is a 2.7-mm reconstruction (recon) plate superiorly and a 2.4mm locking compression plate (LCP) anteriorly. Care is taken to prebend the plates to match the contour of the clavicle. If the fracture is purely transverse and no interfragmentary fixation is possible, the fracture is compressed through a pull screw outside the plate and eccentric placement of screws within the plate. In all cases where the fracture pattern permits, interfragmentary fixation is attempted, ideally through one of the plates.

All patients are placed in a simple sling after surgery and instructed to not bear weight through the operative extremity. Range of motion exercises initiated immediately postoperatively. Once evidence of radiographic healing is present, weight bearing is initiated.

Statistical Analysis

Statistical analyses were performed using STATA software version 14.0 (StataCorp LP, College Station, TX). Descriptive statistics were used to analyze continuous data.

The Wilcoxon signed-rank test was used to test whether the time to union differed between patients with cultures positive for *P. acnes* compared with those without. All analyses that generated *P*-values were 2-tailed.

RESULTS

Twenty consecutive cases of nonunion after primary osteosynthesis of clavicle fractures met the inclusion criteria at our institution in the past 20 years (Table 1). The average age was 44 years (± 13 years), and there were 9 males and 11 females in the cohort. Three patients endorsed tobacco use (15%). Twelve of the 20 patients were initially treated at outside hospitals and presented to our institution after their index procedure; the remaining 8 patients had their index procedures at our institution. Of the patients referred within our institution, 1 of the 8 had their index procedures by a fellowship-trained trauma surgeon within our department, and the remaining 7 patients had their index surgeries at our institution performed by nontrauma fellowship-trained surgeons. The query of the trauma department database identified a total of 183 cases of primary clavicle osteosynthesis during the study period, indicating a 0.55% rate of nonunion. Eighteen patients were initially treated with plate fixation and 2 patients were initially treated with intramedullary nails. Interfragmentary screw fixation was applied in 7 of the 20 index surgeries. All the nonunions in this series were atrophic. All original clavicle fractures were closed injuries. In 4 cases, the nonunions were diagnosed radiographically after the implant was removed from the primary osteosynthesis (20%) (Fig. 1). One patient presented with drainage from the incision; that patient ultimately had 4/5 cultures positive for P. acnes and was treated with an extended course of antibiotics. The remaining patients presented with pain, gross motion, and/or failure of implant (Fig. 2). The average time elapsed between index osteosynthesis and presentation for nonunion was 14.6 months (range 4–37 months).

In all but 2 cases, cultures were taken at the time of revision fixation, and 17 of the 18 patients (94.4%) had

230 | www.jorthotrauma.com

Copyright © 2016 Wolters Kluwer Health, Inc. All rights reserved.

Case	Months From Index Surger to Revision Surgery	y No. of Cultures Taken	Positive Culture?	No. of Positive Cultures	Organism(s)	Treated as Infection?
	11	4	Yes	2	Enterococcus faecalis, P acnes	No
!	37	5	Yes	4	P. acnes	Yes
	9	3	Yes	3	Staphylococcus epidermidis	Yes
ļ	4	0	N/A	0	N/A	No
	30	5	No	0	N/A	No
	21	2	Yes	1	P acnes	Yes
	5	5	Yes	5	P. acnes	Yes
	6	5	Yes	4	P. acnes	Yes
	4	5	Yes	4	P. acnes	Yes
0	7	5	Yes	3	Staphylococcus epidermidis	Yes
1	17	1	Yes	1	P. acnes	Yes
2	26	2	Yes	1	P. acnes	Yes
3	11	5	Yes	1	P. acnes	Yes
4	19	5	Yes	5	P. acnes	Yes
5	12	5	Yes	5	P. acnes	Yes
6	20	6	Yes	5	P. acnes, Staphylococcus auricularis	Yes
7	30	5	Yes	3	P. acnes	Yes
8	12	5	Yes	1	Alpha-Streptococcus	No
9	4	0	N/A	N/A	N/A	No
0	7	5	Yes	1	P. acnes	Yes
otal/Avg	15		17/18			15/18
Case	No. of Cultures I Taken	Revision Surgery Superio Plate	r Revi	sion Surgery Anterior- Inferior Plate	- Initial IF Screw (s)	Revision IF Scr (s)
	4	2.7 recon		2.4 LCP	N	Y
	5	2.7 recon		2.4 LCP	Y	Y
	3	2.7 recon		2.4 LCP	N	N
	0	2.7 recon		2.4 LCP	N	Y
	5	2.7 recon		2.4 LCP	N	Y
	2	2.7 recon		2.4 LCP	Ν	Y
	5	2.7 recon		2.4 LCP	N	Y
	5	2.7 recon		2.4 LCP	N	Y
	5	None		3.5 recon	N	Y
0	5	2.4 LCP		2.7 recon	Y	Y
1	1	None		3.5 recon	Ŷ	Ŷ
2	2	None		3.5 recon	Ŷ	Ŷ
3	5	2.7 recon		2.4 LCP	Y (2)	Ŷ
4	5	2.7 recon		2.4 LCP	N	Y (2)
5	5	2.7 recon		2.4 LCP	N	Y (2)
6	6	2.7 LCP		2.4 LCP	N	N N
7	5	2.7 recon		2.4 LCP	Y	Y
8	5	2.7 recon		2.4 LCP	N	N
9	0	None		3.5 recon	N	Y
9 0	5	3.5 locking		2.4 recon	Y	Y Y
0	5	5.5 IOCKIIIg		2.7 100011	7/20	17/20

positive cultures. Of the 17 patients with positive cultures, 15 were treated for infection with an extended course of antibiotics (Table 2). The culture results of the remaining 2 were considered to be contaminants and were not treated (Table 1). Of the 15 patients treated for infection, 13 had cultures positive for P. acnes (1 of which was a dual infection with *Staphylococcus auricularis* in addition to *P. acnes*), and the remaining 2 patients treated for infection

Copyright © 2016 Wolters Kluwer Health, Inc. All rights reserved.

www.jorthotrauma.com | 231

FIGURE 1. An 18-year-old female sustained a right clavicle fracture (A) and underwent right clavicle open reduction internal fixation (ORIF) (B). She had the clavicular plate removed over 18 months after the index procedure (C). Two days after implant removal, she felt persistent pain in the shoulder and presented with "re-fracture" (D). The patient underwent revision osteosynthesis with a 2.4 locking compression plate anteriorly and a 2.7 reconstruction plate superiorly (E). Radiographs taken at 6 months postoperatively demonstrate healing and maintained alignment (F). ROI, removal of implant. Editor's Note: A color image accompanies the online version of this article.

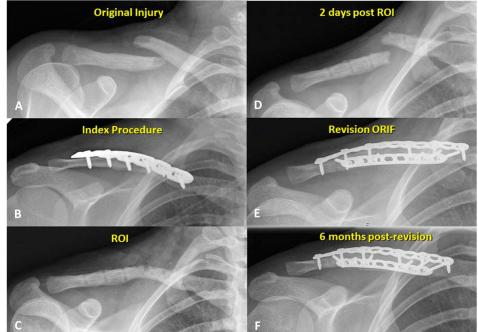

had cultures positive for *Staphylococcus epidermidis*. Of the 2 patients with positive cultures that were regarded as contaminants and not treated with antibiotics, 1 had 1 of 5 cultures positive for an alpha-hemolytic *Streptococcus* species, and the other had 1 of 4 cultures positive for *P. acnes*

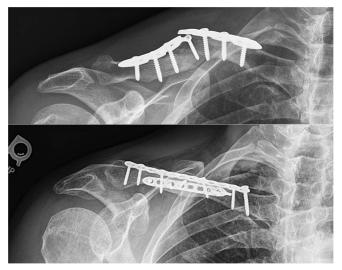

FIGURE 2. Case #15, a 65-year-old male who underwent ORIF of the right clavicle at an outside hospital. He presented 1 year later complaining of fatigue and weakness of his right shoulder. Radiograph at the time demonstrated the broken superior plate and nonunion (above). He underwent removal of the implants, takedown of the nonunion, and revision osteosynthesis with an anterior 2.4-mm locking compression plate and a superior 2.7-mm reconstruction plate (below). Cultures at the time of revision were positive for *P. acnes*.

and 1 of 4 cultures positive for *Enterococcus faecalis*. Of the 18 patients who were cultured intraoperatively, only 1 patient had no positive cultures; all 5 cultures sent from this patient were negative.

In cases of positive cultures, an infectious disease specialist was consulted who gave recommendations for type and duration of antibiotics. Eight patients were treated with a course of intravenous antibiotics on discharge through a peripherally inserted central catheter, and 7 patients were treated with oral antibiotics (Table 2).

For the first 4 cases of the series, a single anterior inferior reconstruction plate was used in the revision surgery. However, midway throughout the study, a new protocol of an anterior locking compression plate in combination with a superior reconstruction plate was adopted. In 17 of the 20 cases, an interfragmentary screw was used. In 18 of 20 cases, bone graft was used; ICBG was used in 8 cases. Demineralized bone matrix was used in 7 cases. In 1 case, bone morphogenetic protein (BMP) (Infuse)[©] was used, and in 2 cases, bone marrow aspirate concentrate was used.

One patient (case #5 with no positive cultures) was lost to follow-up after 5 weeks, and another patient did not initially return for postoperative follow-up but returned for another injury 5 years after the revision surgery and was reassessed. The remaining 18 patients with timely postoperative follow-up achieved union at an average 20.9 weeks (range 5–63 weeks) after revision surgery (Fig. 3). There was no significant difference in time to radiographic union between patients with P. acnes compared with patients without P. acnes cultures (P = 0.8825). Average clinical follow-up was 30 months (range 2–145 months), and the average radiographic follow-up was 33 months (range 2–145 months). No patients required a revision procedure after the nonunion surgery.

232 | www.jorthotrauma.com

Copyright © 2016 Wolters Kluwer Health, Inc. All rights reserved.

Case	Positive Cultures	Organism	Antibiotic Regimen	Antibiotic Duration, wk
2	4/5	P acnes	Rocephin IV \times 6 wk followed by penicillin PO \times 3 mo	16
3	3/3	Staphylococcus epidermis	Rocephin IV and rifampin PO \times 6 wk followed by rifampin PO and cephalexin PO \times 6 wk	12
6	1/2	P acnes	Clindamycin PO	4
7	5/5	P acnes	Amoxicillin PO	16
8	4/5	P acnes	Ciprofloxacin PO and rifampin PO	6
9	4/5	P acnes	Penicillin PO	12
10	3/5	Staphylococcus epidermidis	Linezolid PO	10
11	1/1	P acnes	Clindamycin PO	4
12	1/2	P acnes	Penicillin PO	8
13*	1/5	P acnes	Ceftriaxone IV \times 3 wk followed by daptomycin IV \times 3 wk followed by 4.5 mo suppression with doxycycline PO	24
14	5/5	P acnes	Ceftriaxone IV \times 6 wk followed by amoxicillin PO \times 30 wk	36
15	5/5	P acnes	Ceftriaxone IV \times 6 wk followed by suppression with amoxicillin PO \times 28 wk	34
16	5/6	P acnes, Staphylococcus auricularis	Daptomycin IV	6
17	3/5	P acnes	Ceftriaxone IV \times 6 wk followed by amoxicillin PO \times 24 wk	30
20†	1/5	P acnes	Piperacillin/tazobactam IV \times 5 wk followed by vancomycin IV \times 1 wk followed by rifampin PO and minocycline PO \times 30 wk	36

TABLE 2. Cases of Clavicle Nonunions Treated With Antibiotics for Infection

*This patient was switched to daptomycin after developing neutropenia on ceftriaxone.

†This patient was switched from piperacillin/tazobactam to vancomycin after developing fevers.

IV, intravenous; PO, per os (orally administered).

DISCUSSION

A review of a tertiary center's orthopaedic trauma service database identified 20 cases of nonunion after primary osteosynthesis of closed midshaft clavicle fractures. The purpose of the study was to establish potential causes for nonunion and determine the outcome of a single-stage revision. We noted a surprisingly high rate of infection as 15 of the 18 (83%) cases in which cultures were taken were considered infected and treated with antibiotics. Using treatment principles previously described, all cases with greater than 6-month follow-up achieved radiographic and clinical union after single-stage nonunion takedown and revision open reduction, internal fixation. Targeted antibiotic treatment was added when an infection was diagnosed.

Nonunion as a complication after nonoperative management of clavicle fractures is frequently reported in the literature, 3,13,25 but nonunion as a complication after primary osteosynthesis is not well described. In this series, 94% (17 of 18) of the nonunions had positive cultures, of which 15 were considered to represent the presence of infection. Fourteen of 18 had cultures positive for *P. acnes*. Although *P. acnes* has been reported frequently in open shoulder surgery,^{26,27} only several case studies have documented its association with clavicle fractures.^{19–21} The incidence of infection in this study is higher than the incidence reported in cases of nonunion after osteosynthesis of humerus fractures (28%).²⁸ The incidence of positive culture in this study is also higher than that reported in primary or revision arthroplasty surgery of the shoulder (29%-42%).^{29,30}

As positive cultures are often identified incidentally, the clinical significance of P. acnes presents a quandary for orthopaedic surgeons. A recent diagnostic study found a 20.5% (24 of 117) rate of positive culture for all patients undergoing shoulder surgery using the deltopectoral approach, and 83% of those cultures grew P. acnes.²⁶ In patients undergoing arthroscopic shoulder surgery, the rate of positive culture for P. acnes was reported as high as 56%.³¹ Patel et al³² reported a higher burden of *P. acnes* near the anterior and posterior acromion compared with the axilla. Hudek et al²⁷ reported twice as high of an infection rate when using the anterolateral approach compared with the deltopectoral approach for proximal humerus fractures, which may be secondary to higher bacterial burden in this area. Males have a higher *P. acnes* burden compared with females,²⁷ and lack of hair may be protective against P. acnes colonization.33

Despite the controversy surrounding its clinical importance, the remarkably high incidence of cultures positive for P. acnes (72%) in this series suggests a role of P. acnes in the pathogenesis of clavicle nonunion after primary osteosynthesis. Additional factors that may contribute to the higher rate of infection found in clavicle nonunions in this study compared with nonunions of other long bones after osteosynthesis are the more superficial anatomy of the clavicle, its lack of soft tissue coverage, or the tendency toward stripping the periosteum and blood supply during the dissection to expose the fracture.

Copyright © 2016 Wolters Kluwer Health, Inc. All rights reserved.

www.jorthotrauma.com | 233

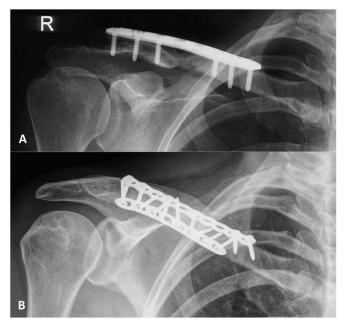

FIGURE 3. Forty-nine-year-old female presented with an atrophic nonunion after primary osteosynthesis of the clavicle (A). The fracture was debrided and a 2.4-mm locking compression plate was applied anteriorly and a 2.7-mm reconstruction plate applied superiorly. At 2 months postoperatively, there was evidence of healing (B).

The current protocol at our institution has evolved to treating *P. acnes* infections with a 6-week course of intravenous antibiotics followed by oral antibiotic suppression, usually until the nonunion heals and/or the implants are removed. Conducting a prospective study to determine the necessity of this antibiotic regimen would be challenging, given the rarity of clavicle nonunions, and the tendency of clinician preference toward treatment. However, we can infer from this series that our treatment protocol of single-stage revision with antibiotic treatment in case of positive cultures and suspicion of infection has resulted in 100% union rate. Although in this series, the preferred method of fixation for clavicle nonunions was with dual plating, others have reported success in treating clavicle nonunions with an anterior plate.³⁴

Technical errors and poor fixation, notably short plate fixation and unicortical screws, have been associated with increased risk of clavicle nonunion in the literature.¹⁸ In this study, interfragmentary fixation was applied during the primary surgery in only 7 of the 20 cases, potentially leading to increased motion at the fracture site and contributing to the development of nonunion in the 13 cases without interfragmentary fixation. In addition to treating the infection, achieving compression through the nonunion site is essential to the procedure's success. Wherever possible, compression was achieved in this series through interfragmentary screw placement. In cases of transverse fractures of the clavicle, compression was achieved either using compression plates and through a pull screw outside the plate. Furthermore, the biomechanical importance of interfragmentary fixation in treating nonunions has previously been described.^{23,28}

As most patients in this series were initially treated at outside institutions and presented to our service for management of their nonunion, there is a possibility of selection bias inherent in this series. In addition, there is a possibility that cases of clavicle osteosynthesis performed at our institution were ultimately treated for nonunions at outside institutions and not included here. Therefore, the 0.55% rate of clavicle nonunion after primary osteosynthesis that we identified may not accurately estimate the rate of nonunion after primary osteosynthesis. Furthermore, throughout the study period, the suspicion for infection was not uniformly high among patients with clavicle nonunions after osteosynthesis. As a result, there is a lack of consistency across the cohort in the number of cultures taken during each case and the antibiotic regimen chosen (Tables 1 and 2). Likewise, histology was not routinely obtained, although histology for indolent orthopaedic P. acnes is often not found to be consistent with infection in our experience. Although histology has proven value for confirming diagnosis of infected total hip and knee arthroplasty, the literature regarding histology in P. acnes shoulder infection is scant and suggests that an altered histologic guideline be considered for diagnosing such infections.35

An additional inherent limitation to this study is the heterogeneity of the 20 patients in this series, with several cases of nonunion identified immediately after implant removal and potentially representing refracture. Given the low-energy nature and proximity of the "re-fracture" to the implant removal, those cases were classified as fibrous nonunions in this series, but they potentially reflect a refracture through a previous screw hole. There was also additional heterogeneity in the choice of antibiotic and duration of antibiotic treatment.

Notably, cases 6, 11, and 12 had only 1 or 2 cultures available for our review, making the positive results difficult to interpret and raising the potential for a laboratory contaminant in these cases (Table 1). In addition, cases 13 and 20 had 1 of 5 positive for bacteria and were treated with antibioticsthese 2 cases could have been interpreted as a contaminant according to many surgeons' protocols. Even if these 2 cases are considered noninfected, this still gives a 13 of 18 (72%) infection rate to the series, which remains clinically important. Recent literature has reported the rate of "surprise" infection in nonunions of long bone fractures as high as 20%.³⁶ The authors recommend obtaining cultures in all cases of nonunions, regarding all positive cultures as infections and treating such patients with antibiotics. Further research is warranted to investigate the cost-effectiveness of this approach.

The main strength of the study is the number of consecutive clavicle nonunions reported and followed for an average 30 months. This is the largest series of clavicle nonunions after primary osteosynthesis and reinforces the need to consider infection when clavicle fractures fail to heal after fixation.

CONCLUSIONS

In our cohort of clavicle nonunions after operative fixation over a 20-year period, we found a high incidence of

234 | www.jorthotrauma.com

Copyright © 2016 Wolters Kluwer Health, Inc. All rights reserved.

indolent infection and a low rate of interfragmentary fixation. Revision surgery for clavicle nonunions should focus of the diagnosis and treatment of potential infection and emphasize compression across the nonunion site with interfragmentary fixation or compression plating. If these issues are addressed, the success rate of single-stage revision surgery is very favorable.

REFERENCES

- Karl JW, Olson PR, Rosenwasser MP. The epidemiology of upper extremity fractures in the United States, 2009. J Orthop Trauma. 2015; 29:e242–e244.
- 2. Neer CS II. Nonunion of the clavicle. J Am Med Assoc. 1960;172: 1006–1011.
- Robinson CM, Court-Brown CM, McQueen MM, et al. Estimating the risk of nonunion following nonoperative treatment of a clavicular fracture. J Bone Joint Surg Am. 2004;86-A:1359–1365.
- Hillen RJ, Burger BJ, Poll RG, et al. Malunion after midshaft clavicle fractures in adults. Acta Orthop. 2010;81:273–279.
- Huttunen TT, Kannus P, Lepola V, et al. Surgical treatment of clavicular fractures in Finland—a register based study between 1987 and 2010. *Injury*. 2013;44:1899–1903.
- Yang S, Werner BC, Gwathmey FW, Jr. Treatment trends in adolescent clavicle fractures. J Pediatr Orthop. 2015;35:229–233.
- d'Heurle A, Le T, Grawe B, et al. Perioperative risks associated with the operative treatment of clavicle fractures. *Injury*. 2013;44:1579–1581.
- Ashman BD, Slobogean GP, Stone TB, et al. Reoperation following open reduction and plate fixation of displaced mid-shaft clavicle fractures. *Injury*. 2014;45:1549–1553.
- McKee RC, Whelan DB, Schemitsch EH, et al. Operative versus nonoperative care of displaced midshaft clavicular fractures: a meta-analysis of randomized clinical trials. J Bone Joint Surg Am. 2012;94:675–684.
- Leroux T, Wasserstein D, Henry P, et al. Rate of and risk factors for reoperations after open reduction and internal fixation of midshaft clavicle fractures: a population-based study in Ontario, Canada. *J Bone Joint Surg Am.* 2014;96:1119–1125.
- Persico F, Lorenz E, Seligson D. Complications of operative treatment of clavicle fractures in a Level I Trauma Center. *Eur J Orthop Surg Traumatol.* 2014;24:839–844.
- Chen CH, Chen JC, Wang C, et al. Semitubular plates for acutely displaced midclavicular fractures: a retrospective study of 111 patients followed for 2.5 to 6 years. J Orthop Trauma. 2008;22:463–466.
- Hill JM, McGuire MH, Crosby LA. Closed treatment of displaced middle-third fractures of the clavicle gives poor results. *J Bone Joint Surg Br.* 1997;79:537–539.
- Murray IR, Foster CJ, Eros A, et al. Risk factors for nonunion after nonoperative treatment of displaced midshaft fractures of the clavicle. *J Bone Joint Surg Am.* 2013;95:1153–1158.
- Wu CL, Chang HC, Lu KH. Risk factors for nonunion in 337 displaced midshaft clavicular fractures treated with Knowles pin fixation. *Arch Orthop Trauma Surg.* 2013;133:15–22.
- Bostman O, Manninen M, Pihlajamaki H. Complications of plate fixation in fresh displaced midclavicular fractures. J Trauma. 1997;43:778–783.

- Schemitsch LA, Schemitsch EH, Kuzyk P, et al. Prognostic factors for reoperation following plate fixation of fractures of the midshaft clavicle. J Orthop Trauma. 2015;29:533–537.
- Shin SJ, Do NH, Jang KY. Risk factors for postoperative complications of displaced clavicular midshaft fractures. *J Trauma Acute Care Surg.* 2012;72:1046–1050.
- Duncan SF, Sperling JW, Steinmann S. Infection after clavicle fractures. *Clin Orthop Relat Res.* 2005;439:74–78.
- 20. Bonnevialle N, Delannis Y, Mansat P, et al. Bilateral clavicle fracture external fixation. *Orthop Traumatol Surg Res.* 2010;96:821–824.
- von Keudell AG, Nelson SB, Jupiter JB. Proprionibacterium acnes infection complicating the operative treatment of clavicle fractures. *OJHMS*. 2015;16:66–74.
- Marsh JL, Slongo TF, Agel J, et al. Fracture and dislocation classification compendium—2007: orthopaedic trauma association classification, database and outcomes committee. *J Orthop Trauma*. 2007;21 (suppl 10):S1–S133.
- Prasarn ML, Achor T, Paul O, et al. Management of nonunions of the proximal humeral diaphysis. *Injury*. 2010;41:1244–1248.
- Nodzo SR, Westrich GH, Henry MW, et al. Clinical analysis of Propionibacterium acnes infection after total knee arthroplasty. *J Arthroplasty*. 2016;31:1986–1989.
- Liu W, Xiao J, Ji F, et al. Intrinsic and extrinsic risk factors for nonunion after nonoperative treatment of midshaft clavicle fractures. *Orthop Traumatol Surg Res.* 2015;101:197–200.
- Mook WR, Klement MR, Green CL, et al. The incidence of Propionibacterium acnes in open shoulder surgery: a controlled diagnostic study. *J Bone Joint Surg Am.* 2015;97:957–963.
- Hudek R, Sommer F, Kerwat M, et al. Propionibacterium acnes in shoulder surgery: true infection, contamination, or commensal of the deep tissue? J Shoulder Elbow Surg. 2014;23:1763–1771.
- Amorosa LF, Buirs LD, Bexkens R, et al. A single-stage treatment protocol for presumptive aseptic diaphyseal nonunions: a review of outcomes. J Orthop Trauma. 2013;27:582–586.
- Kelly JD II, Hobgood ER. Positive culture rate in revision shoulder arthroplasty. *Clin Orthop Relat Res.* 2009;467:2343–2348.
- Levy O, Iyer S, Atoun E, et al. Propionibacterium acnes: an underestimated etiology in the pathogenesis of osteoarthritis? *J Shoulder Elbow* Surg. 2013;22:505–511.
- Sethi PM, Sabetta JR, Stuek SJ, et al. Presence of Propionibacterium acnes in primary shoulder arthroscopy: results of aspiration and tissue cultures. J Shoulder Elbow Surg. 2015;24:796–803.
- 32. Patel A, Calfee RP, Plante M, et al. Propionibacterium acnes colonization of the human shoulder. *J Shoulder Elbow Surg.* 2009;18:897–902.
- Hudek R, Sommer F, Abdelkawi AF, et al. Propionibacterium acnes in shoulder surgery: is loss of hair protective for infection? J Shoulder Elbow Surg. 2016;25:973–980.
- Collinge C, Devinney S, Herscovici D, et al. Anterior-inferior plate fixation of middle-third fractures and nonunions of the clavicle. *J Orthop Trauma*. 2006;20:680–686.
- Grosso MJ, Frangiamore SJ, Ricchetti ET, et al. Sensitivity of frozen section histology for identifying Propionibacterium acnes infections in revision shoulder arthroplasty. *J Bone Joint Surg Am.* 2014;96:442–447.
- Olszewski D, Streubel PN, Stucken C, et al. Fate of patients with a "surprise" positive culture after nonunion surgery. *J Orthop Trauma*. 2016; 30:e19–e23.